NUME SCHOOL OF MEDICINE

Introduction

There are no studies evaluating the ability of a convolutional neural network (CNN) to recognize various patterns of colitis. We investigate whether a CNN differentiate between different can types of colitides, including: active colitis not otherwise specified (AC NOS), microscopic colitis (MC), chronic active colitis (CAC, AKA inflammatory bowel disease pattern), and ischemic colitis (IC), as well as histologically normal colon (NC).

Materials and Methods

reviewed 312 by cases were pathologists gastrointestinal (GI) to standard consensus establish gold diagnoses. The cases were then scanned and analyzed by HALO-AI (Indica Labs, Albuquerque, NM) via randomizing 198 (63%) to a training set (AC NOS=46, CAC=52, IC=30, MC=40, NC=30) and 114 (37%) to a test set (AC NOS=14, CAC=34, IC=20, MC=26, NC=20). A HALO-AI correct area distribution (AD) cutoff of ≥ 50% was required to credit the CNN with a correct diagnosis.

Deep Learning Convolutional Neural Network Can Differentiate Between Most Clinically Relevant Patterns of Colitis

Kaitlyn J. Nielson, MD, Andrew Sanchez, Fred A. Schultz, Jordan Redemann MD, David R. Martin MD, Joshua A. Hanson MD Department of Pathology, University of New Mexico Health Sciences Center and School of Medicine, Albuquerque, New Mexico

Overall, the CNN results were 87% concordant with the gold standard diagnoses (99/114). CNN accuracy rates for each diagnostic category were as follows: AC NOS=43% (6/14), CAC=91% (31/34), IC=95% (19/20), MC=88% (23/26), and NC=100% (20/20) (Figure, A-J).

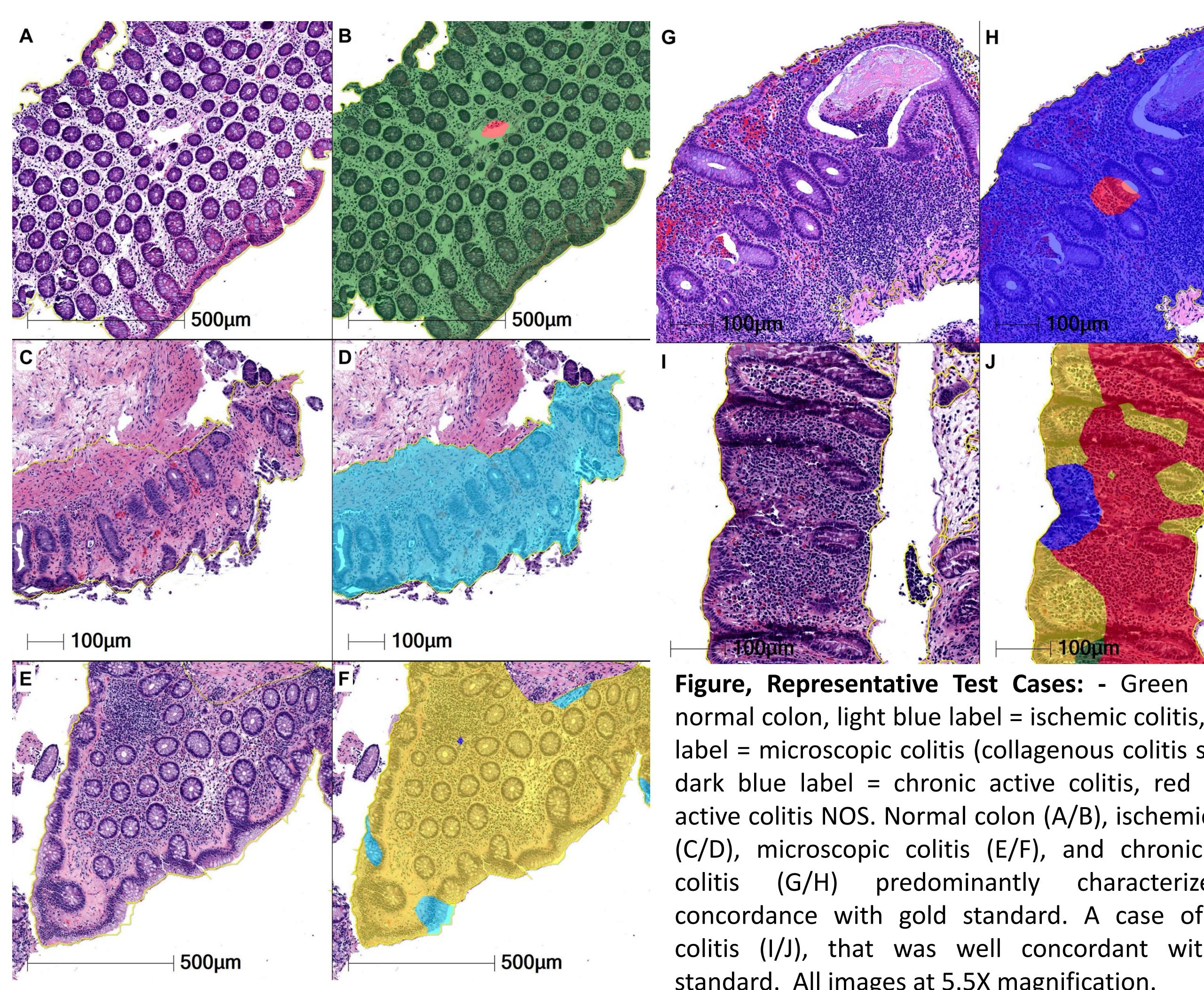

Results

Figure, Representative Test Cases: - Green label = normal colon, light blue label = ischemic colitis, yellow label = microscopic colitis (collagenous colitis shown), dark blue label = chronic active colitis, red label = active colitis NOS. Normal colon (A/B), ischemic colitis (C/D), microscopic colitis (E/F), and chronic active colitis (G/H) predominantly characterized in concordance with gold standard. A case of active colitis (I/J), that was well concordant with gold standard. All images at 5.5X magnification.



Conclusions

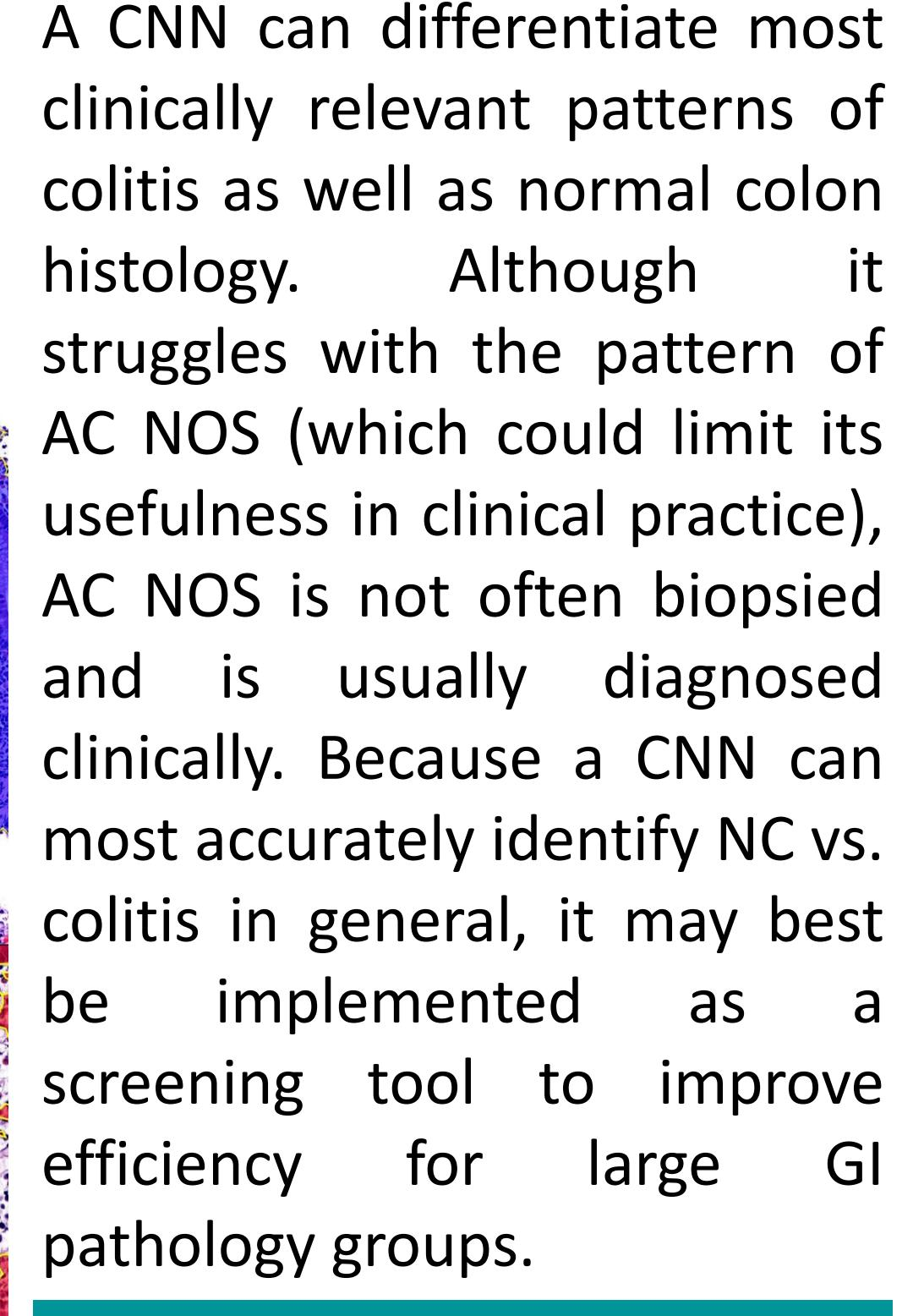

References

Cerilli, L.A. and Greenson, J.K. 2012. The differential diagnosis of colitis in endoscopic biopsy specimens. Archives of Pathology and Laboratory Medicine, 136:854-864.

Chang, H.Y., Jung, C.K., et al. 2019. *Artificial intelligence in pathology*. Journal of Pathology and Translational Medicine, 53:1-12.

Janowczyk, A. and Madbhushi, A. 2016. Deep learning for digital pathology image analysis: A comprehensive tutorial with selected use cases. Journal of Pathology Informatics, 7:29.

Korbar, B., Olofson, A.M., et l. 2017. Deep learning for classification of colorectal polyps on whole-slide images. Journal of Pathology Informatics,

Niazi, M.K.K., Parwani, A.V., and Gurcan, M.N. 2019. Digital pathology and artificial intelligence. Lancet Oncology, 20:253-261.

